Diagnosis and Management of Fibrotic Interstitial Lung Disease: A Primer

Meenakshi Sridhar and Tejaswini Kulkarni

Division of Pulmonary, Allergy and Critical Care Medicine, Department of Medicine, School of Medicine, University of Alabama at Birmingham, Birmingham, AL, USA

ibrotic interstitial lung diseases (flLDs) are a heterogeneous group of disorders that are associated with high morbidity and mortality. The timely recognition of progressive fibrosis can often be challenging, particularly in patients with interstitial lung diseases (lLDs) other than idiopathic pulmonary fibrosis (lPF). The conventional approach to non-IPF ILDs with a mixed inflammatory and fibrotic phenotype has been the judicious use of immunosuppressants and antifibrotics. However, recent studies have enhanced our understanding of the pathophysiology and risk factors for disease progression in flLDs and led to new recommendations for the management of these diseases. In this article, we discuss the current practice guidelines for the diagnosis of flLDs, the approach to clinical progression and the management of patients with flLDs.

Keywords

Antifibrotics, connective tissue diseases, genomic classifier, idiopathic pulmonary fibrosis, immunosuppression, nintedanib, pirfenidone, progressive pulmonary fibrosis, usual interstitial pneumonia

Disclosures: Tejaswini Kulkarni reports speaker and consultation fees from Boehringer Ingelheim Inc. and consultation fees from United Therapeutics Corp and PureTech Lyt-100 Inc. (unrelated to the current work). Meenakshi Sridhar has no financial or non-financial relationships or activities to declare in relation to this article.

Review process: Double-blind peer review.

Compliance with ethics: This article involves a review of the literature and did not involve any studies with human or animal subjects performed by any of the authors.

Data availability: Data sharing is not applicable to this article as no datasets were generated or analyzed during the writing of this article.

Authorship: The named authors meet the International Committee of Medical Journal Editors (ICMJE) criteria for authorship of this manuscript, take responsibility for the integrity of the work as a whole and have given the final approval for the version to be published.

Access: This article is freely accessible at touchRESPIRATORY.com © Touch Medical Media 2024.

Received: 1 September 2023
Accepted: 2 November 2023

Citation: touchREVIEWS in Respiratory & Pulmonary Diseases. 2024;9(1):29-36

Corresponding author: Tejaswini Kulkarni, Tower 422, 1900 University Blvd, Birmingham, 35233, AL, USA. E: tkulkarni@uabmc.edu

 $\mbox{\bf Support:}$ No funding was received in the publication of this article.

Interstitial lung diseases (ILDs) are a heterogeneous group of disorders characterized by inflammation and/or fibrosis. Pulmonary fibrosis develops due to repeated cycles of injury and impaired repair with fibroblast activation and migration with the resultant deposition of extracellular matrix components. This injury may be mediated by environmental, infectious or immune-mediated pathways. Over time, these pathways can become self-sustaining, resulting in progressive fibrosis. A

There are several different types of ILDs based on their aetiology, and understanding the underlying pathogenesis and clinical differences between these conditions is crucial for early treatment. Idiopathic pulmonary fibrosis (IPF) is considered the prototypical progressive fibrosing lung disease.⁵ However, a proportion of non-IPF ILDs can develop a progressive fibrotic phenotype with a prognosis similar to IPF.⁶ These include hypersensitivity pneumonitis (HP), connective tissue disease-associated ILD (CTD-ILD), organizing pneumonia (OP), sarcoidosis, idiopathic nonspecific interstitial pneumonia (NSIP) and unclassifiable ILD.⁷ In this review, we discuss the recent updates in the diagnosis and management of fibrotic interstitial lung diseases (flLDs), including the new definition of progressive pulmonary fibrosis (PPF).⁸

Diagnosis

The determination of the aetiology of ILDs (Figure 1) is vital to treatment and prognostication. The initial workup includes a detailed history, including exposures, medications and family history; physical examination findings; pulmonary function testing (PFT); serologies and high-resolution computed tomography (HRCT) scan. Depending on the results of these tests, other diagnostic modalities, such as bronchoscopy with bronchoalveolar lavage (BAL) and transbronchial forceps biopsies, including genomic classifier (GC), transbronchial lung cryobiopsies (TBLCs) and/or surgical lung biopsies (SLBs), may be necessary. Multidisciplinary discussion (MDD) with a team of pulmonologists, thoracic radiologists and thoracic pathologists is a key component in the diagnosis and management of ILD. P-11

High-resolution computed tomography scan

Fibrotic ILD is characterized by evidence of fibrosis, such as honeycombing or traction bronchiectasis on imaging involving at least 10% of the lungs or on pathology. ^{12,13} Usual interstitial pneumonia (UIP) is described as having basal predominance, peripheral reticulations with honeycombing and traction bronchiectasis. In contrast, NSIP is a homogeneous disease with diffuse ground-glass opacities and subpleural sparing. The pattern of OP is polymorphous, but commonly shows patchy opacities that may be peripheral or peribronchovascular. ^{14,15} Figures 2 and 3 summarize common computed tomography patterns associated with the various ILDs.

Serologies

Although most connective tissue diseases (CTDs) can be associated with pulmonary manifestations, the diagnostic criteria for CTDs, except scleroderma, do not include the presence

29

Figure 1: Aetiologies of interstitial lung diseases

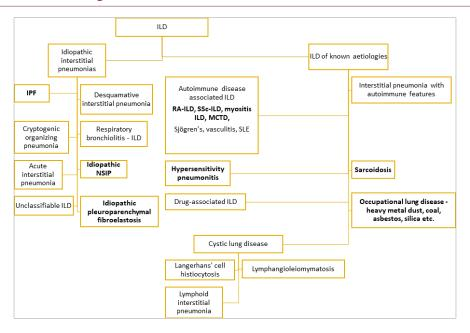

Diseases prone to progressive fibrosis are indicated in bold.

ILD = interstitial lung disease; IPF = idiopathic pulmonary fibrosis; MCTD = mixed connective tissue disease; NSIP = nonspecific interstitial pneumonia; RA-ILD = rheumatoid arthritis-related interstitial lung disease; SLE = systemic lupus erythematosus; SSc-ILD = scleroderma interstitial lung disease.

of ILD.¹⁶ Serologic testing can help identify the aetiology of CTD-ILD or the presence of interstitial pneumonia with autoimmune features for those who may not meet all the criteria for CTD but have suggestive features. The current guidelines from the American Thoracic Society (ATS), European Respiratory Society (ERS), Japanese Respiratory Society (JRS), and Latin American Thoracic Society (ALAT) recommend serologic testing to exclude CTD as a possible aetiology. While the practice patterns regarding specific testing varied among panellists, a complete panel as listed in *Table 1* is recommended.⁹

Bronchoalveolar lavage

Differential cell count on the BAL sample may provide additional information on the diagnosis of ILD.¹⁷ In healthy individuals, BAL fluid is primarily composed of macrophages (80–90%) and about 5–15% lymphocytes.¹⁸ Although studies have shown a difference in cell counts between IPF and non-IPF ILDs, the data are insufficient to utilize within the IPF diagnostic algorithm.⁹ In patients with clinical presentation suggestive of IPF and with UIP patterns on the HRCT scan, BAL is not recommended.⁹ BAL is recommended for patients with probable UIP or an indeterminate pattern chest imaging and when alternate diagnosis, particularly HP, is suspected.^{9,17} Lymphocyte-predominant fluid may be

seen most commonly in cellular HP but can also be present with CTD-ILD or sarcoidosis.¹⁹ The results may be equivocal in fibrotic HP, and a detailed exposure history is vital to the diagnosis. The overall risks of bronchoscopy are minimal but should be carefully considered in individuals with significant resting hypoxia.²⁰

Histopathology

While history, physical examination, imaging and serology can provide a diagnosis in most cases of ILD, sometimes a definitive diagnosis is not apparent. Biopsies may be required to further inform decision making. Over the years, several techniques have evolved, each with its own limitations and advantages.

Transbronchial lung biopsy

Transbronchial lung biopsies (TLBs) are performed using flexible forceps, are minimally invasive procedures and do not require general anaesthesia. This technique is a safe and accessible modality.^{21,22} The diagnostic yield can vary from 30% to 75%, and TLBs show poor concordance with transbronchial cryobiopsy and SLB.^{22,23} In general, it does not have utility in the diagnosis of most ILDs. The genomic classifier (GC) combines RNA sequencing and machine learning algorithms to

Figure 2: Key pattern characteristics on high-resolution computed tomography scans

Definite UIP	Probable UIP	Indeterminate for UIP	Alternate Diagnosis	NSIP
Subpleural and basal predominant reticulations Honeycombing Traction bronchiectasis	Subpleural, basal predominant reticulations Traction bronchiectasis +/- Ground glass in areas with reticulation	Subpleural and basal predominant Subtle reticulations or ground glass	Perilymphatic or centrilobular nodules Upper or mid lung predominant disease Cysts Mosaic attentuation Pleural plaques Dilated oesophagus Predominant ground glass	Diffuse ground glass opacities Subpleural sparing Traction bronchiectasis and reticulations

NSIP = nonspecific interstitial pneumonia; UIP = usual interstitial pneumonia

• HIP • NSIP Probable UIP • OP • NSIP+OP • UIP IPF CTD ILD Miscellaneous • Idiopathic NSIP Unner and middle lode predominant Unclassifiable ILD Sarcoidosis Air trapping • ANCA-vasculitis associated ILD Ground glass centrilobular nodules · Occupational lung disease in early disease

Figure 3: Common imaging patterns associated with different interstitial lung diseases

ANCA = anti-neutrophil cytoplasmic antibodies; CTD = connective tissue disease; CTD = connective tissue disease;

Table 1: Serologic testing in interstitial lung diseases

Antibodies	Extrapulmonary manifestations	Associated CTD
RF and anti-CCP	Polyarthritis, joint deformities, arthralgia and rheumatoid nodules	Rheumatoid arthritis
Anti-ScI70, anti- centromere, anti- RNA polymerase III, CENP-A, CENP-B, RP11, RP155, U1- snRNP RNP A, U1-snRNP RNP C, U1-snRNP RNP-70kd, fibrillarin, Th/To, PM/ ScI-100 and PM/ScI-75	Raynaud's phenomenon, skin tightening, trismus, telangiectasias and capillary dropout	Systemic sclerosis
SSA and SSB	Xerophthalmia and xerostomia	Sjögren's syndrome
Anti-tRNA synthetase Jo-1, PL7, PL12, EJ, OJ, KS Anti-MDA5 (CADM140) Anti-Mi2 SSA-52kD Anti-HMG COR CK and aldolase	Proximal muscle weakness, mechanic's hands and shawl sign	Polymyositis/ dermatomyositis/anti- synthetase syndrome, necrotizing autoimmune myositis
Anti-dsDNA Anti-Smith	Cytopenia, rash, nephritis, neuropsychiatric symptoms, polyarthralgia, serositis and constitutional symptoms	Systemic lupus erythematosus
Anti-U1-RNP Anti-Ku Anti-PM/Scl75 ANA ≥1:320	Raynaud phenomenon, arthritis, puffy fingers, sclerodactyly, serositis and oesophageal dysmotility	Mixed connective tissue disease or overlap syndromes

ANA = anti-nuclear antibodies; anti-PM/Scl = anti-polymyositis/sclerderma; anti-RP = anti-RNA polymerase antibodies; anti-Th/To = antibodies to Th/To ribonucleoprotein; CADM = clinically amyopathic dermatomyositis; CCP = cyclic citrullinated peptide; CENP = centromeric proteins; CK = creatinine kinase; CTD = connective tissue disease; dSDNA = double-stranded deoxyribonucleic acid; HMG COR = 3-hydroxy-2-methylglutaryl-CoA reductase; kD = kilodalton; MDA = melanoma differentiation-associated protein; Mi2 = nucleosome remodeling deacetylase complex; RF = rheumatoid factor; RNA = ribonucleic acid; snRNP = small nuclear ribonucleoprotein; SSA = Sjögren's syndrome antibody A/B; SSB = Sjögren's syndrome antibody B; U1RNP = uridyl-ribonucleoprotein.

better phenotype tissues obtained on transbronchial biopsies.²⁴ GC has a specificity of 92% and a sensitivity of 68% in predicting UIP patterns of fibrosis. While guidelines do not make any recommendations for or against the use of GC, this may aid diagnosis in select patients.^{8,24}

Surgical lung biopsy

Video-assisted thoracoscopic surgery is the preferred approach in patients well enough to tolerate single-lung ventilation. The diagnostic yield of SLB is estimated at 90%, and the risk of pneumothorax and severe bleeding is 6%. Biopsies should be obtained from multiple lobes to account for histopathological variation across the lung. SLBs carry the risk of acute exacerbations and even death; every patient should undergo MDD and be referred for SLB only when noninvasive measures have been inconclusive. Severe physiological impairment can limit the safety of SLB; the current ATS/ERS/JRS/ALAT guidelines suggest TBLC as an alternative in these cases.

Transbronchial lung cryobiopsy

The diagnostic yield of TBLC across studies has been about 79% in patients with undetermined ILD and has around 70% diagnostic agreement with SLB.²⁶⁻²⁸ Current guidelines recommend considering TBLC at an experienced center when available, with emphasis on the need for pulmonologist and thoracic pathologist's expertise. Percent predicted forced vital capacity (ppFVC) <50%, per cent predicted diffusion capacity for carbon monoxide (ppDLCO) <35%, moderate-to-severe pulmonary hypertension (estimated pulmonary systolic pressure >40 mmHg by echocardiography suggestive of although not diagnostic for pulmonary hypertension), other echocardiographic signs of pulmonary hypertension (tricuspid regurgitant velocity >2.8 m/s), significant hypoxaemia and uncorrectable bleeding are risk factors for complications related to TBLC.^{8,29-31}

Disease monitoring and progression

Most clinical trials have used PFT and HRCT scans to monitor flLDs. ^{13,32–36} The frequency of imaging and PFTs requires an individualized approach. ³⁷ Currently, PFTs are recommended at a 3–6-month interval for all flLDs; forced vital capacity (FVC) and diffusion capacity for carbon monoxide (DLCO) are important indicators of disease progression. ^{8,10,38} Serial testing of functional status including a 6-monthly 6-minute walk test

touchREVIEWS in Respiratory & Pulmonary Diseases

would determine disease progression.³⁷ Many biomarkers are involved in various mechanistic pathways of fibrotic diseases, including immunity, epithelial dysfunction and aberrant remodeling. These have shown a correlation with disease outcomes but are not yet validated for use in clinical practice.^{39,40}

The decline in FVC in patients with IPF has been associated with increased mortality and worsening quality of life. Progressive fibrosis is strongly linked to increased morbidity and mortality in patients with ILD. Around 18–36% of non-IPF ILDs develop a progressive phenotype. The timely and accurate diagnosis of PPF is important for the initiation of appropriate treatment strategies and prognostication. The comparison of IPF and non-IPF ILD with the progressive fibrotic phenotype showed a similar decline in FVC and disease progression, which was associated with increased mortality. Disease progression in PPF attributable to fibrosis is defined as having two of the following three criteria: Disease progression in PPF attributable to fibrosis is defined as having two of the following three criteria:

- · Worsening respiratory symptoms
- Physiological evidence of disease progression
 - o Absolute decline in ppFVC by ≥ 5% over 1 year of follow-up
 - Absolute decline in ppDLCO of ≥ 10% within 1 year of follow-up
- Radiological signs of progression
 - o Increased traction bronchiectasis
 - o New ground glass with traction bronchiectasis
 - o Increased reticular abnormalities
 - New or increased honeycombing
 - Volume loss.

A decline in FVC should prompt an investigation to determine if fibrosis is truly the cause of lung function decline or if other factors, such as infections, pulmonary hypertension or other cardiac diseases, are contributing to this decline. There are several risk factors associated with the progression of fibrotic ILD as shown in *Table 2*.¹²

Pharmacological management Idiopathic pulmonary fibrosis

The current recommendation is to manage IPFs with a combination of pharmacological and non-pharmacological interventions.^{8–10} Pharmacotherapy in IPF primarily involves the initiation of antifibrotic therapies (AFTs), which have been found to be safe with long-term use. 51,52 Two AFT drugs, pirfenidone and nintedanib, have been shown to decrease the rate of FVC decline in patients with IPF in randomized controlled trials (RCTs). 53-56 In the ASCEND trial (A randomized, doubleblind, placebo controlled, phase 3 study of the efficacy and safety of pirfenidone in patients with idiopathic pulmonary fibrosis; ClinicalTrials. gov identifier: NCT01366209), pirfenidone demonstrated a 47.9% relative reduction in patients with a 10% FVC decline or death at 52 weeks compared with controls.⁵⁴ INPULSIS 1 and 2 (A 52 weeks, double blind, randomized, placebo-controlled trial evaluating the effect of oral BIBF 1120, 150 mg twice daily, on annual forced vital capacity decline, in patients with idiopathic pulmonary fibrosis [IPF]; Clinical Trials.gov identifier: NCT01335464,) showed a between-group difference of 125.3 mL and 93.7 mL annual FVC change, respectively.⁵³ While both have shown some benefit in limiting acute exacerbations of IPF, this has been less consistent across studies. 53-56 Pooled data from the various RCTs for these therapies suggest improved survival and reduced respiratoryrelated hospitalizations with AFTs, thus improving the life expectancy of patients with this devastating disease. 57-60

While these AFTs have certainly changed the landscape of the treatment of IPF, there are concerns about poor tolerability in the elderly IPF patient population. Pirfenidone can be commonly associated with gastrointestinal

Table 2: Risk factors for progressive fibrosing ILD

Patient factors	Disease-related factors
Low BMI	Low baseline FVC and DLCO
Smoking history	Extent of fibrosis on HRCT
Older age	Among CTDs, RA-ILD and SSc-ILD
	Fibrotic HP, unknown antigen
	Usual interstitial pneumonia pattern on HRCT
	Desaturation during six-minute walk test

BMI = body mass index; DLCO = diffusion capacity for carbon monoxide; FVC = forced vital capacity; HP = hypersensitivity pneumonitis; HRCT = high-resolution computed tomography; RA-ILD = rheumatoid arthritis-related interstitial lung disease; SSc-ILD = scleroderma interstitial lung disease.

(GI) events, including nausea, vomiting, diarrhoea, gastro-oesophageal reflux disease (GORD) and skin-related adverse effects such as rash and photosensitivity. ^{54,55} Nintedanib can be associated with GI side effects, including diarrhoea, nausea and vomiting. Poor appetite and weight loss were reported with both these drugs. ^{53,56} Both AFTs can cause elevation in transaminase levels, and serial monitoring is recommended for patients on therapy. Given the similar efficacy of both AFTs and the lack of biomarkers to suggest a better response in an individual to either drug, discussion of the potential benefits and side effects and involving the patient and caregiver in the decision on which AFT to initiate are crucial. Further discussions regarding the tolerability and, if necessary, dose adjustments should made at every visit. ^{61,62}

Non-idiopathic pulmonary fibrosis fibrotic interstitial lung diseases (non-IPF fILDs)

Immunomodulatory therapies

In CTD-ILDs, immunosuppression is the cornerstone of therapy, with varying levels of evidence for different therapeutic agents. Commonly used agents include cyclophosphamide (CYC), mycophenolate mofetil (MMF), rituximab (RTX), azathioprine (AZA), tocilizumab, methotrexate and prednisone.63 Scleroderma-ILD has been the most investigated CTD; approach to immunosuppression for other CTD-ILDs is largely extrapolated from these data. Scleroderma Lung Study I (Cyclophosphamide versus placebo in scleroderma lung study; ClinicalTrials.gov identifier: NCT00004563) and II (A randomized controlled trial to compare the efficacy of oral mycophenolate mofetil with placebo in patients with systemic sclerosis related early interstitial lung disease; ClinicalTrials.gov identifier: NCT02896205) reported improvement in ppFVC with both MMF and CYC; MMF has become the preferred agent due to a favourable adverse effect profile and similar efficacy compared with CYC. 64,65 Monoclonal antibodies including RTX and tocilizumab have been investigated for the management of systemic sclerosis (SSc). 66-69 While tocilizumab did not meet its primary endpoint of improving the modified Rodnan skin score (mRSS), ppFVC was stabilized in patients with early SSc-ILD and elevated acute-phase reactants.⁶⁹ RTX has shown similar efficacy to CYC, in terms of time to treatment failure and progression-free survival, in patients with severe or progressive CTD-ILDs, with fewer adverse effects.⁶⁷ RTX has also been effective in improving mRSS and ppFVC compared with placebo in patients with SSc.⁶⁸ Guidelines have not standardized the treatment algorithm; MMF is preferred as the initial agent for CTD-ILDs with or without corticosteroids, while RTX and CYC are considered rescue therapies. Monitoring for hepatic, renal and bone marrow functions and opportunistic infections is required while on immunomodulatory therapies.

Corticosteroids have shown improvement in FVC and DLCO in patients with nonfibrotic HP,

but not with predominantly fibrotic HP (fHP).⁷⁰ One study has shown that treatment of fHP with MMF or AZA is associated with improvement in DLCO but not in FVC.⁷¹ However, a shorter telomere length was associated with lower FVC in fHP patients exposed to MMF, similar to IPF patients, and should be considered cautiously.³⁸

Antifibrotics

More recently, AFTs have been investigated in patients with non-IPF fILDs as an additional therapy to immunosuppression and with PPF. The SENSCIS trial (A double blind, randomised, placebo-controlled trial evaluating efficacy and safety of oral nintedanib treatment for at least 52 weeks in patients with systemic sclerosis associated interstitial lung disease [SSc-ILD]; ClinicalTrials.gov identifier: NCT02597933) showed that nintedanib was associated with a significantly lower annual FVC decline compared with placebo in patients with SSc-ILD on a stable background therapy, and should be considered, especially for patients with predominantly fibrotic presentation.¹³ Side effects were similar to those in the IPF trials, irrespective of background therapy. The LOTUSS trial (The LOTUSS trial: An open-label, randomized, phase 2 study of the safety and tolerability of pirfenidone when administered to patients with systemic sclerosis-related interstitial lung disease [SSc-ILD] [LOTUSS]; ClinicalTrials.gov identifier: NCT01933334) reported that the use of pirfenidone in addition to background immunosuppression was safe and effective in SSc-ILD, but further investigation is recommended.⁷² Primarily, GI symptoms including nausea, GORD, fatigue and headache were reported, and tolerability was not affected by concomitant MMF.⁷²

The INBUILD trial (A double blind, randomized, placebo-controlled trial evaluating the efficacy and safety of nintedanib over 52 weeks in patients with progressive fibrosing interstitial lung disease [PF-ILD]; ClinicalTrials. gov identifier: NCT02999178) showed 57% less FVC decline in patients with progressive ILD with the addition of nintedanib when compared with placebo, with the caveat being that study participants were not on background immunosuppression in the initial 6 months.³³ However, the

data from the SENSCIS trial can be taken into consideration when deciding therapeutic strategies in patients with CTD-ILD on immunosuppression 13. The fILDs included in this study were fHP, CTD-ILD and unclassifiable ILD among others. Pirfenidone has shown efficacy in reducing FVC decline in non-IPF progressive fILDs, and while it did not meet its primary endpoint of home spirometry stabilization in unclassifiable ILD, the in-office spirometry results were in favour of pirfenidone. 35,36 This may be considered an alternate antifibrotic among patients intolerant to nintedanib; guidelines do recommend that further studies evaluating the efficacy of pirfenidone in non-IPF ILD are necessary. Although the inclusion criteria for these studies for PPF varied from the current guidelines, criteria recommended per the current guidelines are applicable to clinical practice. And says a most trials on antifibrotics have used FVC as their primary endpoints, and meta-analysis shows a reduction in all-cause mortality and acute exacerbations in IPF. T3,74

Among patients with non-IPF fILDs, particularly, CTD-related ILD and PPF, the question of whether to increase immunosuppression or initiate AFT or both is often raised. While there are no validated biomarkers to inform treatment decisions, several factors including underlying aetiology, extrapulmonary symptoms, HRCT findings, comorbidities and drug tolerability should be taken into consideration. A patient-centred approach with shared decision making and an MDD are optimal for this decision process. Sequential addition of therapy rather than concomitant therapy is advised to enable understanding both efficacy and tolerability of treatment escalation. ¹² Figure 4 depicts the approach to disease progression in non-IPF ILDs and recommended treatment strategies.

Management of comorbidities in fibrotic interstitial lung diseases

Pulmonary hypertension

Pulmonary hypertension due to interstitial lung disease (PH-ILD) has been associated with increased mortality, reduced exercise tolerance and higher supplemental oxygen needs in patients with interstitial lung diseases. Its prevalence ranges from 3% to 86%, with an increasing risk of PH-ILD in more advanced diseases.^{75–77} PH-ILD should be suspected in

Figure 4: Workup of progressive fibrotic interstitial lung diseases



6MWT = 6-minute walk test; BNP = brain natriuretic peptide; CBC = complete blood count; CTD = connective tissue disease; DLCO = diffusion capacity for carbon monoxide; FVC = forced vital capacity; HRCT = high-resolution computed tomography; ILD = interstitial lung disease; NT-pro-BNP = N-terminal pro-brain natriuretic peptide.

touchREVIEWS in Respiratory & Pulmonary Diseases 33

Table 3: Recommendations for lung transplant referral and listing

Timing for referral	Timing of listing
At the time of diagnosis for radiographic or histopathologic evidence of probable or definite UIP patterns	Pulmonary hypertension on right heart catheterization or echocardiography in the absence of left heart disease
FVC <80% predicted or DLCO <40% predicted	Hospitalization for respiratory decline, pneumothorax or acute exacerbation
 Any pulmonary fibrosis with: relative decline in FVC of 10% or relative DLCO decline of ≥15% relative FVC decline of ≥5% with radiographic or clinical progression 	 Any pulmonary fibrosis with: absolute decline in FVC of >10% absolute decline in DLCO of >10% absolute decline in FVC of >5% with radiographic progression
Need for supplemental O ₂ (resting or exertional)	Desaturation to <88% on 6-minute walk distance
Connective tissue disease or familial pulmonary fibrosis	Decline of <50 metres in 6-minute walk distance in 6 months

DLCO = diffusion capacity for carbon monoxide; FVC = forced vital capacity; UIP = usual interstitial pneumonia.

patients with hypoxia or DLCO reduction disproportionate to underlying lung diseases. Most cases of PH-ILD are non-severe, with pulmonary vascular resistance ≤5 Woods units.⁷⁸ The presence of PH-ILD is of great prognostic significance and is an indication for transplant referral if a patient is eligible.⁷⁹ Studies of vasodilator therapies had been largely disappointing until a recent trial of inhaled treprostinil showed promise as a therapeutic agent, with improved 6-min walk distances and a lower risk of clinical worsening.⁸⁰ The most commonly reported side effects were cough, headache, dyspnoea, dizziness, nausea, fatigue and diarrhoea. The current European Society of Cardiology (ESC)/European Respiratory Society (ERS) guidelines on the management of PH-ILD recommend supplemental oxygen and noninvasive ventilation when appropriate and state that inhaled treprostinil may be considered for patients with PH-ILD.⁸¹

Gastro-oesophageal reflux disease

The recent update of the ATS/ERS/JRS/ALAT guidelines made a conditional recommendation to not treat asymptomatic GORD for the purposes of improving respiratory outcomes due to a lack of evidence supporting improved mortality or lung function decline. The guidelines also suggested avoiding referral for anti-reflux surgery for respiratory outcomes due to a similar lack of evidence. However, almost 90% of patients with IPF can experience GORD, and the incidence can vary in non-IPF ILDs due to disease-specific aetiologies, and treatment with anti-reflux medications is recommended for these patients. 86,87

Non-pharmacological interventions

Symptom burden, physical activity, hospitalizations and psychological well-being are important patient-related outcomes in the management of ILDs. Patients with ILDs have greater exercise-induced desaturation and respiratory failure compared with patients with chronic obstructive

pulmonary disease (COPD). ⁸⁸ Exercise training is a key component of pulmonary rehabilitation. Exercise training should be individualized and can improve exercise tolerance, without actual changes in lung function. ⁸⁹ Pulmonary rehabilitation improves healthcare-related quality of life, which persists for months after therapy. ⁹⁰ Long-term oxygen therapy should be administered in patients with ILD with resting hypoxaemia. ¹⁰ Patients with ILD should be referred for lung transplantation and palliative care when appropriate. ^{12,91}

Lung transplantation

Based on the International Society for Heart and Lung Transplant consensus statement, lung transplantation should be considered if the risk of mortality from lung disease in the next 2 years is >50% and the 5-year post-transplant survival is >80%. 91 The recommended approach to lung transplantation for ILD is summarized in *Table 3*. 91 The real-world feasibility of referral and listing is dependent on resources and the level of expertise. Overall, the 5-year post-transplant survival of patients with CTD-ILD is similar to that of those with IPF; however, a thorough evaluation of extrapulmonary manifestations is important in this population. 92,93

Conclusion

Fibrotic ILDs, both IPF and non-IPF, are progressive diseases associated with increased morbidity and mortality. Early recognition of clinical and radiographic progression is pivotal to the timely management of these patients. Antifibrotics are the mainstay of treating progressive fibrotic diseases. Comorbidities, such as pulmonary hypertension, ongoing inflammation due to CTD, infection or fluid overload, are important differentials that should be evaluated. The role of genetic testing and biomarkers in identifying at-risk individuals in clinical settings is yet to be determined. Further investigation into the management of PPF is needed \Box

- Wijsenbeek M, Suzuki A, Maher TM. Interstitial lung diseases. Lancet. 2022;400:769–86. DOI: 10.1016/S0140-6736(22)01052-2.
- Spagnolo P, Distler O, Ryerson CJ, et al. Mechanisms of progressive fibrosis in connective tissue disease (CTD)associated interstitial lung diseases (ILDs). Ann Rheum Dis. 2021;80:143–50. DOI: 10.1136/annrheumdis-2020-217230.
- Kulkarni T, O'Reilly P, Antony VB, et al. Matrix remodeling in pulmonary fibrosis and emphysema. Am J Respir Cell Mol Biol. 2016;54:751–60. DOI: 10.1165/rcmb.2015-0166PS.
 Wijsenbeek M, Cottin V. Spectrum of fibrotic lung diseases. N
- Engl J Med. 2020;383:2485–6. DOI: 10.1056/NEJMc2031135.

 Richeldi L, Collard HR, Jones MG. Idiopathic pulmonary fibrosis
- Richeldi L, Collard HR, Jones MG. Idiopathic pulmonary fibrosis. Lancet. 2017;389:1941–52. DOI: 10.1016/S0140-6736(17)30866-8.
- Olson AL, Gifford AH, Inase N, et al. The epidemiology of idiopathic pulmonary fibrosis and interstitial lung diseases at risk of a progressive-fibrosing phenotype. Eur Respir Rev. 2018;27:180077. DOI: 10.1183/16000617.0077-2018.
- Cottin V, Hirani NA, Hotchkin DL, et al. Presentation, diagnosis and clinical course of the spectrum of progressive-fibrosing interstitial lung diseases. *Eur Respir Rev*. 2018;27:180076. DOI: 10.1183/16000617.0076-2018.
- Raghu G, Remy-Jardin M, Richeldi L, et al. Idiopathic pulmonary fibrosis (an update) and progressive pulmonary fibrosis in adults: An official ATS/ERS/JRS/ALAT clinical practice guideline.
- Am J Respir Crit Care Med. 2022;205:e18–47. DOI: 10.1164/rccm.202202-0399ST.
- Raghu G, Remy-Jardin M, Myers JL, et al. Diagnosis of idiopathic pulmonary fibrosis. An official ATS/ERS/JRS/ALAT clinical practice guideline. Am J Respir Crit Care Med. 2018;198:e44–68. DOI: 10.1164/rccm.201807-1255ST.
- Raghu G, Collard HR, Egan JJ, et al. An official ATS/ERS/JRS/ ALAT statement: Idiopathic pulmonary fibrosis: Evidencebased guidelines for diagnosis and management. Am J Respir Crit Care Med. 2011;183:788–824. DOI: 10.1164/rccm.2009-040GL.

- Flaherty KR, King TE Jr, Raghu G, et al. Idiopathic interstitial pneumonia: What is the effect of a multidisciplinary approach to diagnosis? *Am J Respir Crit Care Med*. 2004;170:904–10. DOI: 10.1164/rccm.200402-147OC.
- Rajan SK, Cottin V, Dhar R, et al. Progressive pulmonary fibrosis: An expert group consensus statement. *Eur Respir J*. 2023;61:2103187. DOI: 10.1183/13993003.03187-2021. Distler O, Gahlemann M, Maher TM. Nintedanib for systemic
- sclerosis-associated interstitial lung disease. *N Engl J Med*. 2019;381:1596–7. DOI: 10.1056/NEJMc1910735.
- Lynch DA, Travis WD, Müller NL, et al. Idiopathic interstitial pneumonias: CT features. *Radiology*. 2005;236:10–21. DOI: 10.1148/radiol.2361031674.
- Cherian SV, Patel D, Machnicki S, et al. Algorithmic approach to Cherian's V, Pater D, Machinick S, et al. Algorithmic approach to the diagnosis of organizing pneumonia: A correlation of clinical, radiologic, and pathologic features. *Chest.* 2022;162:156–78. DOI: 10.1016/j.chest.2021.12.659.

 Mackintosh JA, Wells AU, Cottin V, et al. Interstitial pneumonia
- with autoimmune features: Challenges and controversies. *Eur Respir Rev.* 2021;30:162. DOI: 10.1183/16000617.0177-2021.
- Raghu G, Remy-Jardin M, Ryerson CJ, et al. Diagnosis of hypersensitivity pneumonitis in adults. An official ATS/JRS/ ALAT clinical practice guideline. Am J Respir Crit Care Med.
- 2020;202:e36-69. DOI: 10.1164/rccm.202005-2032ST. Meyer KC, Raghu G. Bronchoalveolar lavage for the evaluation of interstitial lung disease: Is it clinically useful? *Eur Respir J.* 2011;38:761–9. DOI: 10.1183/09031936.00069509.
- Wahlström J, Berlin M, Sköld CM, et al. Phenotypic analysis of lymphocytes and monocytes/macrophages in peripheral blood and bronchoalveolar lavage fluid from patients with pulmonary sarcoidosis. *Thorax*. 1999;54:339–46. DOI: 10.1136/ thx 54 4 339
- Molyneaux PL, Smith JJ, Saunders P, et al. BAL is safe and well tolerated in individuals with idiopathic pulmonary fibrosis: An analysis of the PROFILE study. *Am J Respir Crit Care Med*
- 2021;203:136–9. DOI: 10.1164/rccm.202004-1138LE. Wahidi MM, Argento AC, Mahmood K, et al. Comparison of forceps, cryoprobe, and thoracoscopic lung biopsy for the diagnosis of interstitial lung disease – The CHILL study. Respiration. 2022;101:394–400. DOI: 10.1159/000519674. Koslow M, Edell ES, Midthun DE, et al. Bronchoscopic
- cryobiopsy and forceps biopsy for the diagnostic evaluation of diffuse parenchymal lung disease in clinical practice. *Mayo* Clin Proc Innov Qual Outcomes. 2020;4:565–74. DOI: 10.1016/j. mayocpigo.2020.05.005.
- Dhooria S, Sehgal IS, Aggarwal AN, et al. Diagnostic yield and safety of cryoprobe transbronchial lung biopsy in diffuse parenchymal lung diseases: Systematic review and meta-analysis. Respir Care. 2016;61:700–12. DOI: 10.4187/ respcare.04488.
- Kheir F, Uribe Becerra JP, Bissell B, et al. Use of a genomic classifier in patients with interstitial lung disease: A systematic review and meta-analysis. Ann Am Thorac Soc. 2022;19:827-32 DOI: 10.1513/AnnalsATS.202102-1970C.
- Morris D, Zamvar V. The efficacy of video-assisted thoracoscopic surgery lung biopsies in patients with interstitial lung disease: A retrospective study of 66 patients. *J Cardiothorac Surg*. 2014;9:45. DOI: 10.1186/1749-8090-9-45.
- Troy LK, Grainge C, Corte TJ, et al. Diagnostic accuracy of transbronchial lung cryobiopsy for interstitial lung disease diagnosis (COLDICE): A prospective, comparative study. Lancet Respir Med. 2020;8:171–81. DOI: 10.1016/S2213: 2600(19)30342-X. Bondue B, Pieters T, Alexander P, et al. Role of transbronchial
- lung cryobiopsies in diffuse parenchymal lung diseases: Interest of a sequential approach. *Pulm Med*
- 2017;2017:6794343. DOI: 10.1155/2017/6794343. Cho R, Zamora F, Gibson H, Dincer HE. Transbronchial lung cryobiopsy in the diagnosis of interstitial lung disease: A retrospective single-center experience. *J Bronchology Interv*
- Pulmonol. 2019;26:15–21. DOI: 10.1097/LBR.00000000000000514. Bondue B, Schlossmacher P, Allou N, et al. Trans-bronchial lung Boritude B, Scritossmacher P, Allou N, et al. Italis-broitchial rung cryobiopsy in patients at high-risk of complications. *BMC Pulm Med.* 2021;21:135. DOI: 10.1186/s12890-021-01503-9.

 Lentz RJ, Argento AC, Colby TV, et al. Transbronchial cryobiopsy for diffuse parenchymal lung disease: A state-of-the-art
- review of procedural techniques, current evidence, and future challenges. *J Thorac Dis.* 2017;9:2186–203. DOI: 10.21037/ jtd.2017.06.96.
 Takashima Y, Shinagawa N, Morinaga D, et al. Risk of
- bleeding associated with transbronchial biopsy using flexible bronchoscopy in patients with echocardiographic or chest CT evidence of pulmonary hypertension. BMC Pulm Med. 2022;22:449. DOI: 10.1186/s12890-022-02245-y.
 Takizawa A, Kamita M, Kondoh Y, et al. Current monitoring and
- treatment of progressive fibrosing interstitial lung disease: A survey of physicians in Japan, the United States, and the European Union. *Curr Med Res Opin*. 2021;37:327–39. DOI: 10.1080/03007995.2020.1860920.
- Flaherty KR, Wells AU, Cottin V, et al. Nintedanib in progressive fibrosing interstitial lung diseases. N Engl J Med. 2019;381:1718–27. DOI: 10.1056/NEJMoa1908681. Ghazipura M, Mammen MJ, Herman DD, et al. Nintedanib in
- progressive pulmonary fibrosis: A systematic review and meta-analysis. *Ann Am Thorac Soc.* 2022;19:1040–9. DOI: 10.1513/ AnnalsATS.202103-3430C.
 Behr J, Prasse A, Kreuter M, et al. Pirfenidone in patients
- with progressive fibrotic interstitial lung diseases other than idiopathic pulmonary fibrosis (RELIEF): A double-blind, randomised, placebo-controlled, phase 2B trial. *Lancet Respir Med*. 2021;9:476–86. DOI: 10.1016/S2213-2600(20)30554-3.
- Maher TM, Corte TJ, Fischer A, et al. Pirfenidone in patients with unclassifiable progressive fibrosing interstitial lung disease:

- A double-blind, randomised, placebo-controlled, phase 2 trial. Lancet Respir Med. 2020;8:147–57. DOI: 10.1016/S2213-2600(19)30341-8.
- Nambiar AM, Walker CM, Sparks JA, Monitoring and management of fibrosing interstitial lung diseases: A narrative review for practicing clinicians. *Ther Adv Respir Dis*. 2021;15:17534666211039771. DOI
- 10.1177/17534666211039771. Adegunsoye A, Morisset J, Newton CA, et al. Leukocyte telomere length and mycophenolate therapy in chronic hypersensitivity pneumonitis. *Eur Respir J.* 2021;57:2002872 DOI: 10.1183/13993003.02872-2020. Inoue Y, Kaner RJ, Guiot J, et al. Diagnostic and prognostic
- biomarkers for chronic fibrosing interstitial lung diseases with a progressive phenotype. *Chest*. 2020;158:646–59. DOI: 10.1016/j. chest.2020.03.037.
- Maher TM, Nambiar AM, Wells AU. The role of precision medicine in interstitial lung disease. Eur Respir J. 2022;60:2102146. DOI: 10.1183/13993003.02146-2021
- Cullinan P, Reid P. Pneumoconiosis. *Prim Care Respir J.* 2013;22:249–52. DOI: 10.4104/pcrj.2013.00055.
 Fernández Pérez ER, Swigris JJ, Forssén AV, et al. Identifying an inciting antigen is associated with improved survival in patients with chronic hypersensitivity pneumonitis. *Chest.* 2013;144:1644–51. DOI: 10.1378/chest.12-2685.
- Lubin M, Chen H, Elicker B, et al. A comparison of health-related quality of life in idiopathic pulmonary fibrosis and chronic hypersensitivity pneumonitis. *Chest.* 2014;145:1333–8. DOI: 10.1378/chest.13-1984.
- Nardi A, Brillet P-Y, Letournelin P, et al. Stage IV sarcoidosis: Comparison of survival with the general population and causes of death. Eur Respir J. 2011;38:1368-73. DOI 10.1183/09031936.00187410.
- Yunt ZX, Solomon JJ. Lung disease in rheumatoid arthritis. Rheum Dis Clin North Am. 2015;41:225–36. DOI: 10.1016/j. rdc.2014.12.004.
- Ryerson CJ, Urbania TH, Richeldi L, et al. Prevalence and
- prognosis of unclassifiable interstitial lung disease. Eur Respir J. 2013;42:750–7. DOI: 10.1183/09031936.00131912. Guler SA, Winstone TA, Murphy D, et al. Does systemic sclerosis-associated interstitial lung disease burn out? Specific phenotypes of disease progression. *Ann Am Thorac Soc.* 2018;15:1427–33. DOI: 10.1513/AnnalsATS.201806-
- Reiseter S, Gunnarsson R, Mogens Aaløkken T, et al Progression and mortality of interstitial lung disease in mixed connective tissue disease: A long-term observational
- nationwide cohort study. *Rheumatology*. 2018;57:255–62. DOI: 10.1093/rheumatology/kex077.

 Zamora-Legoff JA, Krause ML, Crowson CS, et al. Progressive decline of lung function in rheumatoid arthritis-associated interstitial lung disease. Arthritis Rheumatol. 2017;69:542–9. DOI: 10.1002/art.39971.
- DOI: 10.1002/art.3yy71.

 Brown KK, Schlenker-Herceg R, Wells AU. The natural history of progressive fibrosing interstitial lung diseases *Eur Respir J.* 2020;56:2003967. DOI: 10.1183/13993003.03967-2020.

 Crestani B, Huggins JT, Kaye M, et al. Long-term safety and
- tolerability of nintedanib in patients with idiopathic pulmonary fibrosis: Results from the open-label extension study, INPULSIS: ON. Lancet Respir Med. 2019;7:60-8. DOI: 10.1016/S2213
- Cottin V, Koschel D, Günther A, et al. Long-term safety of pirfenidone: Results of the prospective, observational PASSPORT study. ERJ Open Res. 2018;4:00084-2018. DOI 10.1183/23120541.00084-2018.
- 10.1183/23120541.00084-2018. Richeldi L, du Bois RM, Raghu G, et al. Efficacy and safety of nintedanib in idiopathic pulmonary fibrosis. *N Engl J Med*. 2014;370:2071–82. DOI: 10.1056/NEJMoa1402584. King TE, Bradford WZ, Castro-Bernardini S, et al. A phase 3 trial
- of pirfenidone in patients with idiopathic pulmonary fibrosis. *N* Engl J Med. 2014;370:2083–92. DOI: 10.1056/NEJMoa1402582. Noble PW, Albera C, Bradford WZ, et al. Pirfenidone in patients with idiopathic pulmonary fibrosis (CAPACITY): Two randomised trials. Lancet. 2011;377:1760-9. DOI: 10.1016/S0140-6736(11)60405-4.
- Richeldi L, Costabel U, Selman M, et al. Efficacy of a tyrosine kinase inhibitor in idiopathic pulmonary fibrosis. *N Engl J Med*. 2011;365:1079–87. DOI: 10.1056/NEJMoa1103690. Lancaster L, Crestani B, Hernandez P, et al. Safety and survival
- data in patients with idiopathic pulmonary fibrosis treated with nintedanib: Pooled data from six clinical trials. *BMJ Open Respir Res*. 2019;6:e000397. DOI: 10.1136/bmjresp-2018-000397. Richeldi L, Cottin V, du Bois RM, et al. Nintedanib in patients
- with idiopathic pulmonary fibrosis: Combined evidence from the TOMORROW and INPULSIS(R)) trials. Respir Med. 2016;113:74–9. DOI: 10.1016/j.rmed.2016.02.001.

 Ley B, Swigris J, Day B-M, et al. Pirfenidone reduces respiratory-
- related hospitalizations in idiopathic pulmonary fibrosis Am J Respir Crit Care Med. 2017;196:756–61. DOI: 10.1164/ rccm.201701-00910C. Nathan SD, Albera C, Bradford WZ, et al. Effect of pirfenidone
- on mortality: Pooled analyses and meta-analyses of clinical trials in idiopathic pulmonary fibrosis. *Lancet Respir Med*. 2017;5:33–41. DOI: 10.1016/S2213-2600(16)30326-5. Nathan SD, Lancaster LH, Albera C, et al. Dose modification
- and dose intensity during treatment with pirfenidone: Analysis of pooled data from three multinational phase III trials. *BMJ Open Respir Res.* 2018;5:e000323. DOI: 10.1136/bmjresp-2018-000323.
- Podolanczuk AJ, Cottin V, A narrative review of real-world data on the safety of nintedanib in patients with idiopathic pulmonary fibrosis. *Adv Ther*. 2023;40:2038–50. DOI: 10.1007/ s12325-023-02454-9.

- van den Bosch L, Luppi F, Ferrara G, Mura M. Immunomodulatory treatment of interstitial lung disease. *Ther Adv Respir Dis.* 2022;16:17534666221117002. DOI: 10.1177/17534666221117002.
- Tashkin DP, Roth MD, Clements PJ, et al. Mycophenolate mofetil versus oral cyclophosphamide in scleroderma-related interstitial lung disease (SLS II): A randomised controlled,
- double-blind, parallel group trial. *Lancet Respir Med*. 2016;4:708–19. DOI: 10.1016/S2213-2600(16)30152-7. Tashkin DP, Elashoff R, Clements PJ, et al. Cyclophosphamide versus placebo in scleroderma lung disease. *N Engl J Med*.
- 2006;354:2655–66. DOI: 10.1056/NEJMoa055120.
 Antoniou KM, Margaritopoulos GA, Tomassetti S, et al. Interstitial lung disease. *Eur Respir Rev*. 2014;23:40–54. DOI: 10.1183/09059180.00009113.
- Maher TM, Tudor VA, Saunders P, et al. Rituximab versus intravenous cyclophosphamide in patients with connective tissue disease-associated interstitial lung disease in the UK (RECITAL): A double-blind, double-dummy, randomised controlled, phase 2B trial. *Lancet Respir Med*. 2023;11:45–54. DOI: 10.1016/S2213-2600(22)00359-9.
- Ebata S, Yoshizaki A, Oba K, et al. Safety and efficacy of Rituximab in systemic sclerosis (DESIRES): A double-blind, investigator-initiated, randomised, placebo-controlled trial. *Lancet Rheumatol*. 2021;3:e489–97. DOI: 10.1016/S2665-9913(21)00107-7
- Khanna D, Lin CJF, Furst DE, et al. Tocilizumab in systemic sclerosis: A randomised, double-blind, placebo-controlled, phase 3 trial. Lancet Respir Med. 2020;8:963-74. DOI: 10.1016/ S2213-2600(20)30318-0.
- De Sadeleer LJ, Hermans F, De Dycker E, et al. Effects of corticosteroid treatment and antigen avoidance in a large hypersensitivity pneumonitis cohort: A single-centre cohort study. *J Clin Med*. 2018;8:14. DOI: 10.3390/jcm8010014.
- Morisset J, Johannson KA, Vittinghoff E, et al. Use of mycophenolate mofetil or azathioprine for the management of chronic hypersensitivity pneumonitis. Chest. 2017;151:619-25.
- DOI: 10.1016/j.chest.2016.10.029.
 Khanna D, Albera C, Fischer A, et al. Phase II study of the safety and tolerability of pirfenidone in patients with scleroderma-associated interstitial lung disease: The LOTUSS trial. J Rheumatol. 2016;43:1672-9. DOI: 10.3899/ jrheum.151322.
 Petnak T, Lertjitbanjong P, Thongprayoon C, Moua T. Impact
- of antifibrotic therapy on mortality and acute exacerbation in idiopathic pulmonary fibrosis: A systematic review and meta-analysis. *Chest*. 2021;160:1751–63. DOI: 10.1016/j. chest.2021.06.049.
- Khor YH. Antifibrotic therapy for idiopathic pulmonary fibrosis: Combining real world and clinical trials for totality of evidence.
- Chest. 2021;160:1589–91. DOI: 10.1016/j.chest.2021.07.033.
 Raghu G, Amatto VC, Behr J, Stowasser S. Comorbidities in idiopathic pulmonary fibrosis patients: A systematic literature review. *Eur Respir J*. 2015;46:1113–30. DOI: 10.1183/13993003.02316-2014.
 King CS, Brown AW, Shlobin OA, et al. Prevalence and impact
- of WHO group 3 pulmonary hypertension in advanced idiopathic nonspecific interstitial pneumonia. Eur Respir J.
- collegatin: Independent interestual priedurionia. Edi Respir J. 2018;52:1800545. DOI: 10.1183/13993003.00545-2018.

 Oliveira RKF, Pereira CAC, Ramos RP, et al. A haemodynamic study of pulmonary hypertension in chronic hypersensitivity pneumonitis. Eur Respir J. 2014;44:415–24. DOI: 10.1183/09031936.00010414. Lettieri CJ, Nathan SD, Barnett SD, et al. Prevalence and
- outcomes of pulmonary arterial hypertension in advanced idiopathic pulmonary fibrosis. *Chest*. 2006;129:746–52. DOI: 10.1378/chest.129.3.746.
 King CS, Shlobin OA. The trouble with group 3 pulmonary
- hypertension in interstitial lung disease: Dilemmas in diagnosis and the conundrum of treatment, Chest. 2020:158:1651-64 DOI: 10.1016/j.chest.2020.04.046. Waxman A, Restrepo-Jaramillo R, Thenappan T, et al. Inhaled
- treprostinil in pulmonary hypertension due to interstitial lung disease. *N Engl J Med*. 2021;384:325–34. DOI: 10.1056/ NEJMoa2008470.
- Humbert M. Kovacs G. Hoeper MM, et al. ESC/ERS guidelines for the diagnosis and treatment of pulmonary hypertension. Eur Heart J. 2022;43:3618–731. DOI: 10.1093/eurheartj/ehac237.
- Kreuter M, Spagnolo P, Wuyts W, et al. Antacid therapy and disease progression in patients with idiopathic pulmonary fibrosis who received pirfenidone. *Respiration*. 2017;93:415–23. DOI: 10.1159/000468546.
- Kreuter M, Wuyts W, Renzoni E, et al. Antacid therapy and disease outcomes in idiopathic pulmonary fibrosis; A pooled analysis. Lancet Respir Med. 2016;4:381-9. DOI: 10.1016/S2213-2600(16)00067-9.
- Raghu G, Pellegrini CA, Yow E, et al. Laparoscopic anti-reflux surgery for the treatment of idiopathic pulmonary fibrosis (WRAP-IPF): A multicentre, randomised, controlled phase 2 trial. *Lancet Respir Med*. 2018;6:707–14. DOI: 10.1016/S2213-
- 2600(18)30301-1. Linden PA, Gilbert RJ, Yeap BY, et al. Laparoscopic fundoplication in patients with end-stage lung disease awaiting transplantation. *J Thorac Cardiovasc Surg.* 2006;131:438–46.
- transplantation. J Thorac Cardiovasc Surg. 2006;131:438–46
 DOI: 10.1016/j.jtcvs.2005.10.014.
 Raghu G, Freudenberger TD, Yang S, et al. High prevalence
 of abnormal acid gastro-oesophageal reflux in idiopathic
 pulmonary fibrosis. Eur Respir J. 2006;27:136–42. DOI:
 10.1183/09031936.06.00037005.
 Tobin RW, Pope CE 2nd, Pellegrini CA, et al. Increased
 prevalence of gastroesophageal reflux in patients with
 idiopathic pulmonary fibrosis. Am J Respir Crit Care Med. 1998;158:1804-8. DOI: 10.1164/ajrccm.158.6.9804105.

touchREVIEWS in Respiratory & Pulmonary Diseases 35

- Wytrychowski K, Hans-Wytrychowska A, Piesiak P, et al. Pulmonary rehabilitation in interstitial lung diseases: A review of the literature. Adv Clin Exp Med. 2020;29:257–64. DOI: 10.17219/acem/115238.
- Nici L, Donner C, Wouters E, et al. American Thoracic Society/ European Respiratory Society statement on pulmonary rehabilitation. Am J Respir Crit Care Med. 2006;173:1390–413. DOI: 10.1164/rccm.200508-1211ST.
- Dowman L, Hill CJ, May A, Holland AE. Pulmonary rehabilitation for interstitial lung disease. *Cochrane Database Syst Rev*. 2021;2:CD006322. DOI: 10.1002/14651858.CD006322.pub4.
- Leard LE, Holm AM, Valapour M, et al. Consensus document for the selection of lung transplant candidates: An update from the International Society for Heart and Lung Transplantation. J Heart Lung Transplant. 2021;40:1349–79. DOI: 10.1016/j. healun.2021.07.005.
- Courtwright AM, El-Chemaly S, Dellaripa PF, Goldberg HJ. Survival and outcomes after lung transplantation for non-scleroderma connective tissue-related interstitial lung disease. J Heart Lung Transplant. 2017;36:763–9. DOI: 10.1016/j. healun.2016.12.013.
- Takagishi T, Ostrowski R, Alex C, et al. Survival and extrapulmonary course of connective tissue disease after lung transplantation. *J Clin Rheumatol*. 2012;18:283–9. DOI: 10.1097/ RHU.0b013e3182676089.